

# Supplementary Appendix

This appendix has been provided by the authors to give readers additional information about their work.

Supplement to: Gloyn AL, Pearson ER, Antcliff JF, et al. Activating Mutations in the Gene Encoding the ATP-Sensitive Potassium-Channel Subunit Kir6.2 and Permanent Neonatal Diabetes. *N Engl J Med* 2004;350:1838-49.



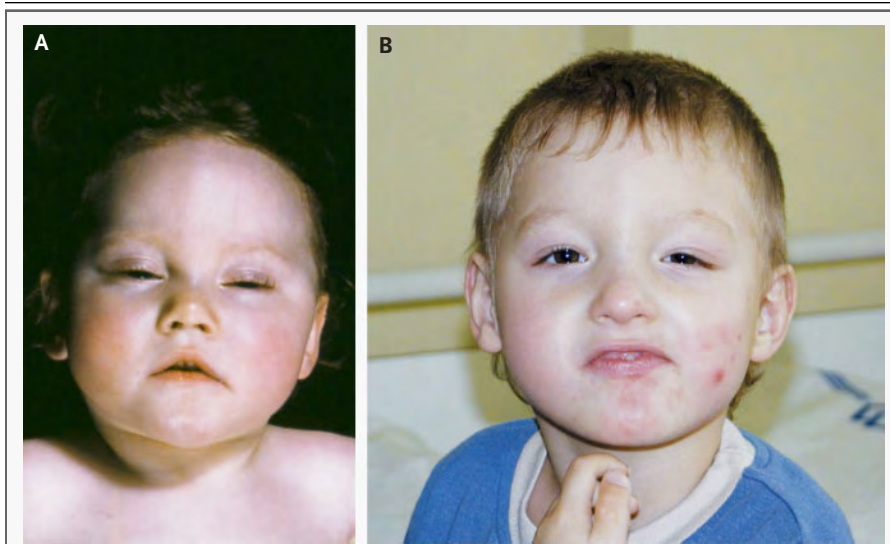

**Supplementary Appendix 1. Photographs of Patients with Neonatal Diabetes and Neurologic Abnormalities.**

The photographs illustrate the dysmorphic features of a prominent metopic suture, downturned corners of the mouth, and ptosis. Panel A shows the proband from family ISPAD 43, and Panel B the proband from family ISPAD 27.