

Supplementary Appendix

This appendix has been provided by the authors to give readers additional information about their work.

Supplement to: Limchawalit K, Suchato C. Tsunami sinusitis. *N Engl J Med* 2005;352:e23.



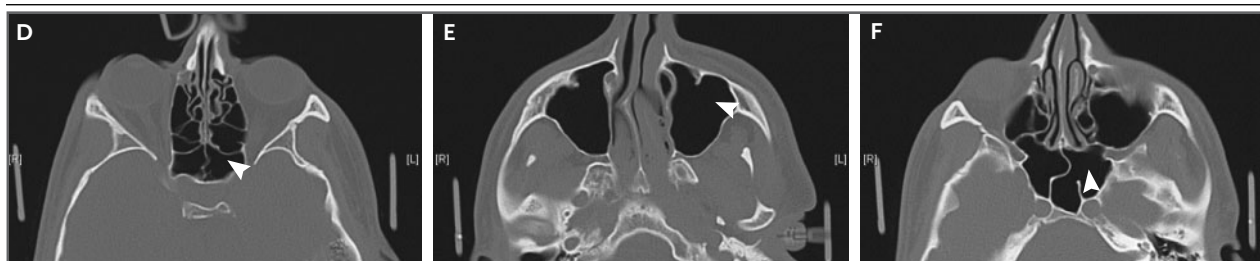

Supplemental Appendix Figure. Normally Aerated Ethmoid (Panel D), Maxillary (Panel E), and Sphenoid (Panel F) Sinuses.