IMAGES IN CLINICAL MEDICINE

Green Nails



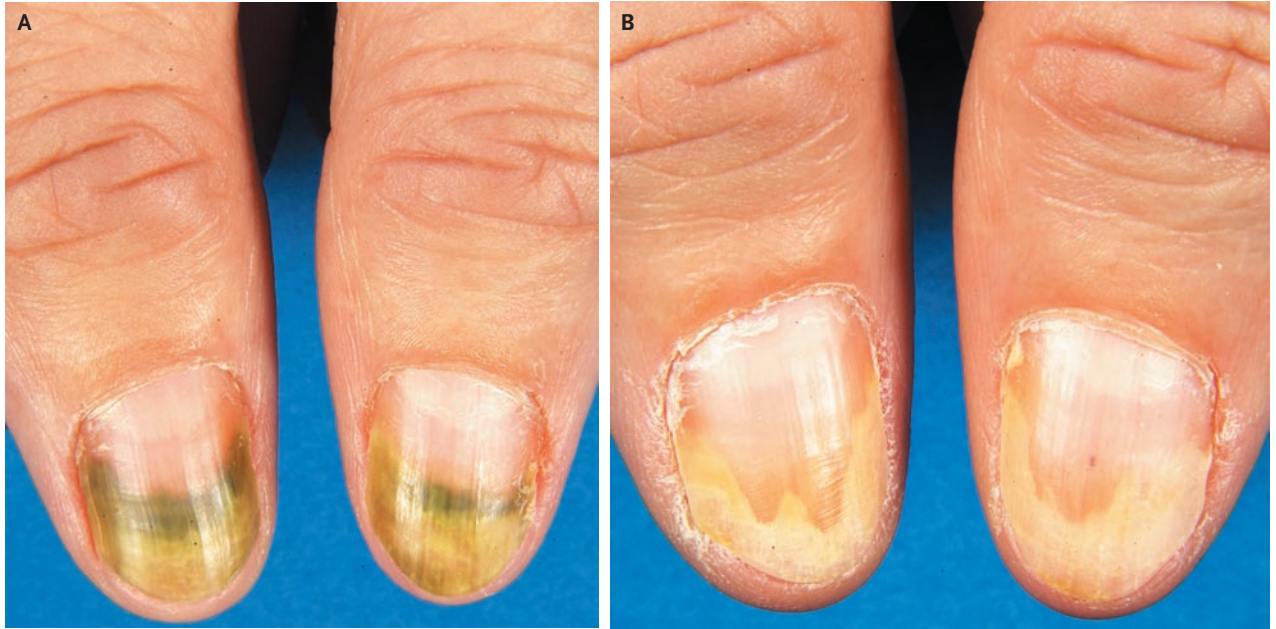

A 53-YEAR-OLD INTENSIVE CARE NURSE RECEIVING MONOTHERAPY WITH efalizumab for psoriasis involving her arms, legs, and nails presented with a several-week history of slowly progressive green discoloration of both thumbnails, which were affected by psoriasis-induced onycholysis (Panel A). Bacteriologic examination of nail scrapings revealed the presence of fluoroquinolone-sensitive *Pseudomonas aeruginosa* and *Klebsiella pneumoniae*. After 2 weeks of treatment with topical nadifloxacin, the nail color returned to normal (Panel B). Green nails, a form of chromonychia, may be caused by bacterial infection with *P. aeruginosa*. This syndrome is typically seen in patients with nail disease such as onycholysis, onychotillomania, or paronychia, particularly in those whose abnormal nails have been exposed to moist environments. The green color is caused by the fluorescent siderophore pyoverdin, produced by *P. aeruginosa*. The infection may have been acquired when the patient was gardening or even at work, despite the wearing of gloves when caring for patients. As seen in this case, topical antibiotic therapy treats the bacterial infection and results in normalization of the nail color.

Copyright © 2009 Massachusetts Medical Society.

Ulrich R. Hengge, M.D.

Hautzentrum Duesseldorf
Duesseldorf 40210, Germany
henuli@web.de

Virginia Bardeli, M.D.

Heinrich Heine University of Duesseldorf
Duesseldorf 40225, Germany

WEB-ONLY IMAGES IN CLINICAL MEDICINE

Click on "Featured Images" at NEJM.org to see the *Journal's* Web-only Images in Clinical Medicine. The Images are listed (with e page numbers) in the table of contents of the printed *Journal* the week they are published and are compiled at NEJM.org.